MAYO CLINIC LABORATORIES

Newborn Screen Follow-up for Guanidinoacetate Methyltransferase Deficiency

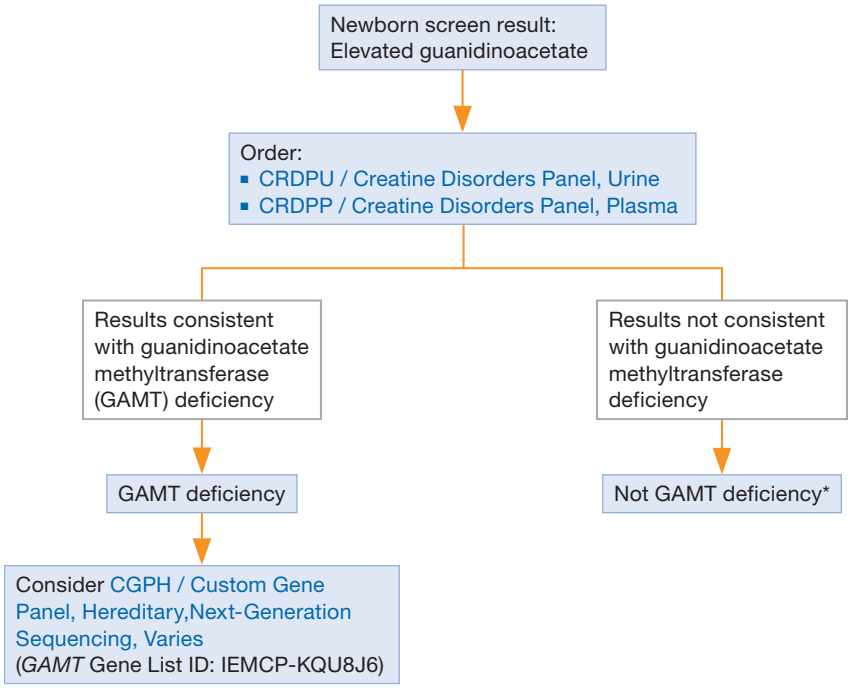

Clickable PDF
Click on blue tests to view test catalog information

* If clinical suspicion is high, consider brain MR spectroscopy

© Mayo Foundation for Medical Education and Research (MFMER). All rights reserved.

Reviewed
05/2025